



Implant placement and simultaneous crestal sinus lift

Patient History

Patient had a missing molar which had triggered resorption to the bone, lowering the sinus floor. The condition was to be treated with an implant and a crestal sinus lift to ensure sufficient height for the device.

Process & Conclusion

After a careful osteotomy, InterOss® granules were grafted through the opening prior to implant installation. Follow-up X-ray at 3 months shows the maintained thickness of the grafted bone and, at 8 months, a highly observable formation of new cortical bone with increased height.



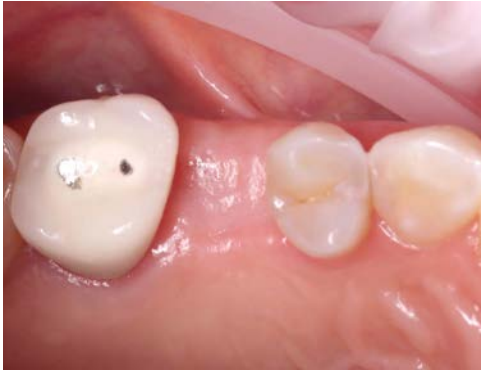

Pre-operative view.



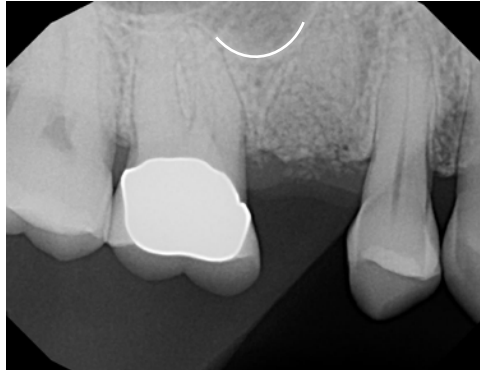

Pre-operative X-ray.



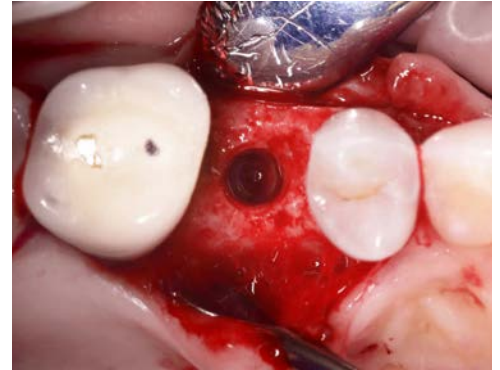

An osteotomy to prepare for implant placement.



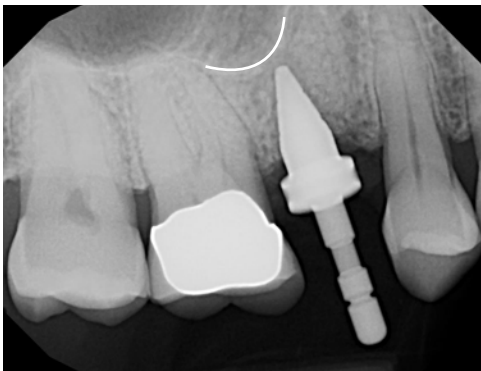

Intra-osteotomy X-ray.



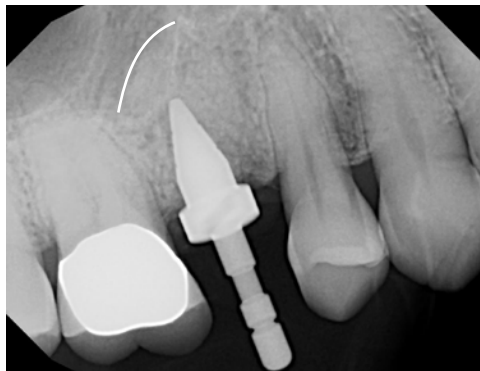

X-ray shows InterOss® placement.



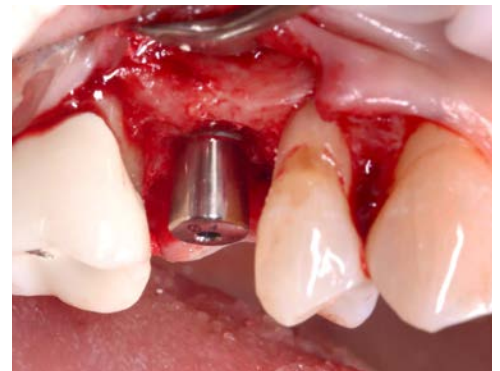

Implant placement and healing abutment connection.



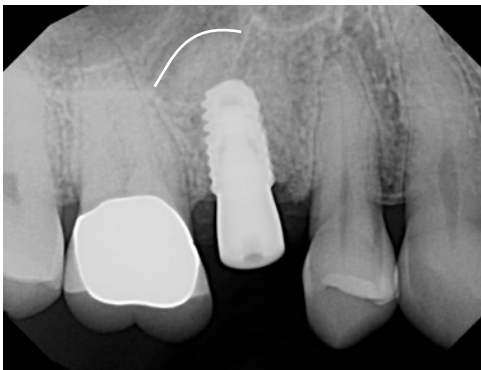

Post-surgical X-ray.



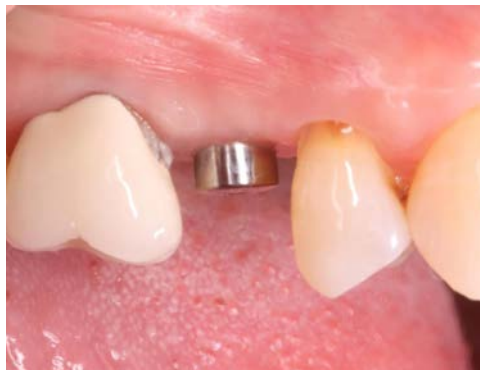

Post-loading view at 3 months.



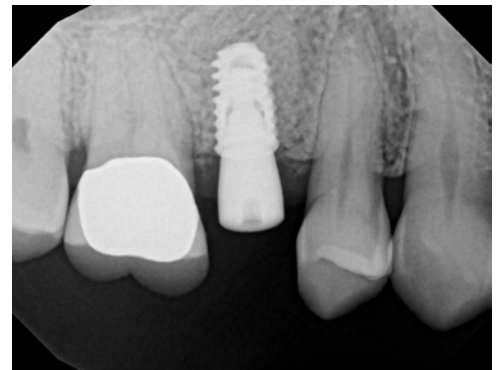

Post-loading X-ray at 3 months.



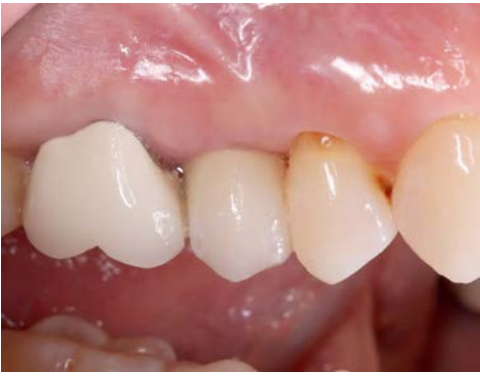

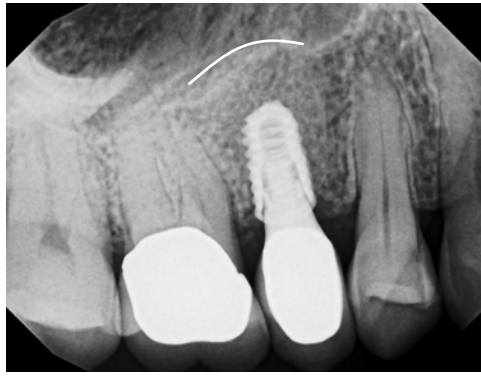

Post-operative at 8 months and crown placement. Post-operative X-ray at 8 months.